Close	Print
[previous]	

• High-Resolution Image (1592KB)

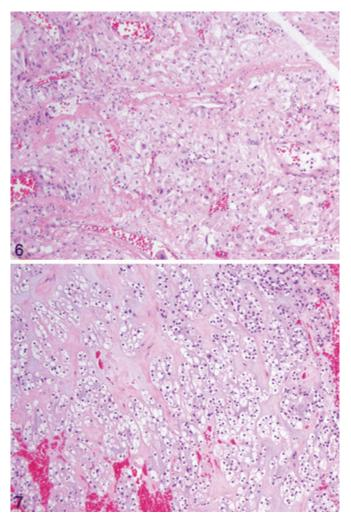

Figure 6.

In some cases of epithelioid angiomyolipoma there is a superficial resemblance to clear cell renal cell carcinoma. The vasculature in epithelioid angiomyolipoma is typically characterized by thick-walled hyalinized vessels (hematoxylin-eosin, original magnification ×200).

Figure 7. Rarely, in renal oncocytomas one may see cytoplasmic clearing as shown in this case. This is usually a focal finding that is present in areas of stromal hyalinization (hematoxylin-eosin, original magnification ×100).

[previous]